

Review Article

A Review on Role of Laser Photocoagulation Therapy in Diabetic Retinopathy

M. Sushma*, T. V. V. Vidyadhar, M. Babu M.D., R. Mohan raj Department of Pharmacy Practice, Raghavendra Institute of Pharmaceutical Education & Research, RIPER. K R Palli Cross, Near S.K University, Anantapuramu District, Andhra Pradesh, India *sushma.banthi@gmail.com



ABSTRACT

Diabetic retinopathy, one of the leading causes of blindness for diabetic patients between the ages of 20 and 74. The clinical research provides control of blood glucose and blood pressure substantially reduces the risk of blindness due to diabetic retinopathy, many patients develop this eye disease and are at risk for serious vision loss, sometimes even despite outstanding metabolic control. Diabetic retinopathy occurs when high blood glucose damages the micro blood vessels in the retina which leads to leakage of small amounts of blood, serum, blood fats and blood proteins proliferates to vision loss and formation of scar tissue. Here the retinal laser therapy also called as laser photocoagulation has greatly reduced the number of patients who lose vision to Diabetic retinopathy. Laser photocoagulation refers to the precise and concentrated application of high energy light, typically of a single wavelength called monochromatic light.

Keywords: Laser Photocoagulation Therapy, Diabetic Retinopathy, macular oedema

DIABETIC RETINOPATHY^[1]

Diabetic retinopathies the most common diabetic eye disease, occurs due to change in the retinal blood vessels. Sometimes these vessels swell and leak fluid or even close off completely. Usually it affects both eyes. People who are having this often don't notice changes in their vision in the early stages of disease. But as the disease progresses, usually causes vision loss that in many cases cannot be reversed.

LASER PHOTOCOAGULATION ^{[1][2]}

Laser photocoagulation surgery is used to treat a number of eye diseases and has become widely used in recent decades. During the procedure, a laser is used to finely cauterize ocular blood vessels to attempt to bring about various Therapeutic benefits^[1]. In diabetic retinopathy it is done to reduce the risk of vision loss. This involves directing a highfocused beam of light energy to create a coagulative response in the target tissue. In non-proliferative diabetic retinopathy (NPDR), laser photocoagulation is indicated in the treatment of clinically significant macular oedema.

EPIDEMIOLOGY^[3]

Diabetic retinopathy is the leading cause of new blindness in persons aged 25-74 years in the United States. Approximately 700,000 persons in the United States have proliferative diabetic retinopathy, with an annual incidence of 65,000. A recent estimate of the prevalence of diabetic retinopathy in the United States showed a high prevalence of 28.5% among those with diabetes aged 40 years and older.

How to cite this article: M Sushma, TVV Vidyadhar, M Babu, R Mohanraj; A Review on Role of Laser Photocoagulation Therapy in Diabetic Retinopathy; PharmaTutor; 2015; 3(2); 8-18



There are two types of diabetic retinopathy:

TYPES OF DIABETIC RETINOPATHY

1. Nonproliferative diabetic retinopathy (NPDR)^{[4] [5]}

Non-proliferative diabetic retinopathy (NPDR) is the earliest stage of diabetic retinopathy. With this condition, damaged blood vessels in the retina begin to leak extra fluid and small amounts of blood into the eye. Sometimes, deposits of cholesterol or other fats from the blood may leak into the retina. NPDR can cause changes in the eye, including:

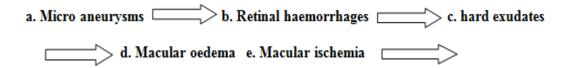

a. Small bulges in blood vessels of the retina that often leak fluid.

b. Tiny spots of blood that leak into the retina.

c. Deposits of cholesterol or other fats from the blood that have leaked into the retina.

d. Swelling or thickening of the macula caused by fluid leaking from the retina's blood vessels. The macula doesn't function properly when it is swollen. Macular oedema is the most common cause of vision loss in diabetes.

e. Small blood vessels (capillaries) close. Your vision blurs because the macula no longer receives enough blood to work properly.

Many people with diabetes have mild NPDR, which usually does not affect their vision. However, if their vision is affected, it is the result of macular oedema and macular ischemia.

2. Proliferative diabetic retinopathy (PDR)^{[4] [5]} Proliferative diabetic retinopathy (PDR) mainly occurs when many of the blood vessels in the retina close, preventing enough blood flow. In an attempt to supply blood to the area where the original vessels closed, the retina responds by growing new blood vessels. This is called neovascularisation. However, these new blood vessels are abnormal and do not supply the retina with proper blood flow. The new vessels are also often accompanied by scar tissue that may cause the retina to wrinkle or detach. PDR may cause more severe vision loss than NPDR because it can affect both central and peripheral vision. PDR affects vision in the following ways:

Vitreous haemorrhage:	Delicate new blood vessels bleed into the vitreous, the gel in the centre of the eye preventing light rays from reaching the retina. If the vitreous haemorrhage is small, you may see a few dark floaters. A very large haemorrhage might block out all vision, allowing you to perceive only light and dark. Vitreous haemorrhage alone does not cause permanent vision loss. When the blood clears, your vision may return to its former level unless the macula has been damaged
Traction retinal detachment:	Scar tissue from neovascularisation shrinks, causing the retina to wrinkle and pull from its normal position. Macular wrinkling can distort your vision. More severe vision loss can occur if the macula or large areas of the retina are detached.



Neovascular glaucoma: eye. Pressure builds up in the eye, a particularly severe condition that causes dan to the optic nerve. When blood sugar levels are too high for extended periods of to it can damage capillaries that supply blood to the retina. Over time, these block vessels begin to leak fluids and fats, causing oedema. Eventually, these vessels of		If a number of retinal vessels are closed, neovascularisation can occur in the iris. In this condition, the new blood vessels may block the normal flow of fluid out of the eye. Pressure builds up in the eye, a particularly severe condition that causes damage to the optic nerve. When blood sugar levels are too high for extended periods of time, it can damage capillaries that supply blood to the retina. Over time, these blood vessels begin to leak fluids and fats, causing oedema. Eventually, these vessels can close off, called ischemia. These problems are signs of non-proliferative diabetic retinonathy (NPDR)
--	--	--

Different sites of diabetic occurrence in retina:

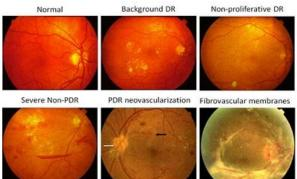

Reference # 11

Signs & Symptoms ^[5]:

- Blurred vision, Sudden loss of vision in one eye, Seeing rings around lights, Dark spots or flashing lights

- It is also important to note that pregnancy and high blood pressure may aggravate diabetic retinopathy.

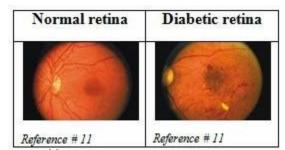



People with untreated diabetes are 25 times more at risk for blindness than the general population. The longer a person has had diabetes, the higher the risk of developing diabetic retinopathy. Fortunately, with regular, proper eye care and treatment when necessary, the incidence of severe vision loss has been greatly reduced. If you have diabetes, your ophthalmologist can help to prevent serious vision problems.

Pathogenesis of Diabetic retinopathy^[2]:

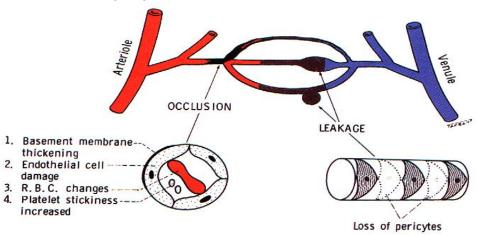



Diagnosis^[3]:

Laboratory studies of HbA1c levels are important in the long-term follow-up care of patients with diabetes and diabetic retinopathy. Imaging studies used in the diagnosis of diabetic retinopathy include the following:

- Fluorescein angiography: Micro aneurysms appear as pinpoint, hyperfluorescent lesions in early phases of the angiogram and typically leak in the later phases of the test.

- Optical coherence tomography scanning: Administered to determine the thickness of the

retina and the presence of swelling within the retina, as well as vitraeo-macular traction.

- B-scan ultrasonography

Risk Factors^{[3] [6]}

- Poorly-controlled diabetes
- High blood pressure
- Long-term duration of diabetes
- Elevated blood cholesterol levels
- Sleep apnea

Reference # 11	Reference # 11	Reference #11	Reference # 11
Fundus photograph of early background diabetic retinopathy showing multiple micro aneurysms.	Retinal findings in background diabetic retinopathy, including blot haemorrhages (long arrow), micro aneurysms (short arrow), and hard exudates (arrowhead).	An area of neovascularisation that leaks Fluorescein on angiography	New vessel formation on the surface of the retina (neovascularisation elsewhere)

Different diagnostic retina showing signs of diabetic retinopathy:

Reference # 11	Reference #11	Reference #11	Reference #11
Pre-proliferative diabetic retinopathy with extensive haemorrhages and exudate formation and a pre-retinal (subhyaloid) haemorrhage.	Proliferative diabetic retinopathy with new vessel formation	Diabetic Retinopathy recently treated with laser photocoagulation	Fluorescein angiogram demonstrating foveal dye leakage caused by macular oedema



TREATMENT AND DRUGS MANAGEMENT

Primary prevention^{[3] [7] [8]}

Glycaemic control	Blood pressure control
Optimal glycaemic control (usually aiming to bring HbA1c levels to <7%, ideally around 6.5%) is associated with improved long-term outcomes and delayed progression of retinopathy. However, in some cases, particularly with pre-proliferative and proliferative retinopathy, intensive glycaemic control (e.g. HbA1c at 6.0%) can initially bring on a decompensation and worsening of symptoms and signs and is also associated with increased mortality. Pioglitazone should be avoided in the presence of macula oedema.	or lower) reduces the progression of DR significantly and is associated with a 32% reduction in diabetes- related deaths. If possible, aim for systolic ≤130 mm Hg in those with established retinopathy and/or nephropathy. Specific therapies blocking the renin- angiotensin system (RAS) may have additional benefits, particularly for mild retinopathy, but should be

Lipid control	Smoking cessation
Lipid-lowering therapy has been shown to reduce the risk	The Diabetic Retinopathy Candesartan Trials (DIRECT)
of progression of diabetic retinopathy, particularly	looked at the effect of candesartan, an angiotensin-II
macular oedema and exudation. Consider adding	receptor antagonist, on these patients and found
fenofibrate to a statin for non-proliferative retinopathy in	somewhat equivocal results. In patients with type 1
type 2 diabetes. A healthy, balanced diet and exercise	diabetes, there was a modestly reduced incidence of
should be discussed with the patient. The Fenofibrate	retinopathy by 18% but there was no effect on the
Intervention and Event Lowering in Diabetes (FIELD) study	progression of existing retinopathy. In patients with
was more promising, showing that fenofibrate, a lipid-	type 2 diabetes, there was a significantly increased
lowering fibrate, reduced the need for laser treatment of	regression of existing retinopathy by 34% and
sight-threatening DR (either for macular oedema or	progression was reduced by 13% (this last finding was
proliferative retinopathy) by 31% over five years.	not statistically significant

Treatment for diabetic retinopathy depends on the stage of the disease and is directed at trying to slow or stop the progression of the disease. In mild cases, treatment for diabetic retinopathy is not necessary. Regular eye exams are critical for monitoring progression of the disease. Strict control of blood sugar and blood pressure levels can greatly reduce or prevent diabetic retinopathy. In more advanced cases, treatment is recommended to stop the damage of diabetic retinopathy, prevent vision loss, and potentially restore vision.

Treatment options include^{[9] [10]}:

Anti-VEGF therapy (Avastin, Lucent is, Eylea)	Intraocular steroid injection
Anti-VEGF therapy involves the injection of the	Intraocular steroid injection is a treatment for diabetic
medication into the back of your eye. The medication is	macular oedema. This therapy helps reduce the amount
an antibody designed to bind to and remove the excess	of fluid leaking into your retina, resulting in visual
VEGF (vascular endothelial growth factor) present in the	improvement. Due to the chronic nature of diabetic eye
eye that is causing the disease state. The FDA has	disease, this treatment may need to be repeated or
approved Lucent is for macular oedema and additional	combined with laser therapy to obtain maximum or
treatment options include Avastin and Eylea.	lasting effect.
Laser surgery	Vitrectomy
Laser surgery is often helpful in treating diabetic	Vitrectomy may be recommended in advanced
retinopathy. To reduce macular oedema, a laser is	proliferative diabetic retinopathy. During this
focused on the damaged retina to seal leaking retinal	microsurgical procedure that is performed in the



vessels. For abnormal blood vessel growth (neovascularisation), the laser treatments are delivered over the peripheral retina. The small laser scars that result will reduce abnormal blood vessel growth and help bond the retina to the back of your eye, thus preventing retinal detachment. Laser surgery may be performed in your ophthalmologist's office or in an outpatient clinic. Laser surgery can greatly reduce the chance of severe visual impairment.

Retinal laser photocoagulation treatment^[12]

Photocoagulation involves protein denaturation and is the result of tissue absorption of radiant energy with conversion to heat^{[12] [13]}. It should not to be confused with photo-disruption and photo-ablation, which entail distinct molecular reactions and are utilised more commonly in the anterior segment and for refractive eye surgery. While photocoagulation is possible using visible light, the invention of laser revolutionised retinal therapy by facilitating more precise, reliable and less painful of photocoagulation. application Its effectiveness and non-invasive methods of application have made laser photocoagulation the standard of care for many retinal conditions.

Laser Wavelengths in Laser Photocoagulation:

Photocoagulators produced light comprised of various wavelengths within the visible and infrared spectrum. Hence, full thickness retinal burns were achieved rather than tissue specific burns that were later made possible by laser photocoagulators^[14]. The first ophthalmic laser was the ruby laser, invented by Maimann in 1960. In addition to its efficacy in controlling PDR, this solid-state laser was more compact and reliable than its predecessor the xenon-arc coagulator. Then in 1968, L'Esperance introduced the argon laser which led to the operating room, the blood-filled vitreous is removed and replaced with a clear solution. Your ophthalmologist may wait several months to a year to see if the blood will clear on its own before going ahead with surgery. In addition to a Vitrectomy, retinal repair may be necessary if scar tissue has detached the retina from the back of your eye. Severe loss of vision or even blindness can result if surgery is not performed to reattach the retina.

widespread use of ophthalmic laser photocoagulation^[15].

Clinical Applications of Laser Photocoagulation ^{[12] [16]}:

- Diabetic Retinopathy is categorised into nonproliferative diabetic retinopathy(NPDR) and proliferative diabetic retinopathy (PDR).

- NPDR is characterised by varying degrees of microaneurysms, retinal haemorrhages, hard exudates, cotton wool spots, macular oedema, venous beading and loops, intra-retinal microvascular abnormalities, and capillary non-perfusion.

- New vessel formation is the hallmark of PDR and is usually found in conjunction with variable degrees of the above features. These vessels are fragile and associated with fibrosis and traction. If allowed to proliferate, there is an increased risk of vitreous haemorrhage and retinal detachment.

- Diabetic macular oedema (DMO) can occur at any stage of DR and is the leading cause of severe visual morbidity in diabetic patients^[17].

- Retinal thickening is a consequence of accumulated fluid originating from leaking microaneurysms and diffuse capillary leakage. Leaking microaneurysms can be treated with focal laser, while diffuse capillary leakage requires application of macular grid laser, which spares the foveal avascular zone.

Common retinal conditions treated w	with types of lasers ^[12]	ł
-------------------------------------	--------------------------------------	---

Retinal condition	Laser therapy ^{[12] [18] [19]}
Proliferative diabetic retinopathy (PDR)	Panretinal photocoagulation (PRP) involves 1000-2000
New abnormal retinal vessels with varying degrees of	laser burns to the peripheral retina. Subsequent



microaneurysms, haemorrhages, hard exudates, cotton wool spots.	regression of neovascularisation reduces the chance of vitreous haemorrhage and tractional retinal detachment.
Diabetic macular oedema (DMO)	Focal laser targets leaking microaneurysms. Macular
Leaking microaneurysms or diffuse capillary leakage	grid laser targets diffuse capillary leakage.
cause retinal thickening.	The foveal avascular zone is not lasered
Macular oedema in branch retinal vein occlusion (BRVO) Oedema develops due to increased capillary permeability and release of angiogenic growth factors after BRVO	Macular grid laser as for DMO
<u>Central retinal vein occlusion (CRVO)</u> Obstruction of venous outflow can result in retinal haemorrhages, oedema and ischaemia.	Chorioretinal venous anastamosis is achieved through targeted laser photocoagulation that allows venous blood to bypass the site of obstruction and enter the choroid. PRP can be done if neovascularisation occurs
<u>Retinal tears</u> The site of fluid egress that results in rhegmatogenous retinal detachment	Retinopexy is performed by laser application around the break to seal retina to RPE and choroid
Retinopathy of prematurity (ROP) Proliferative retinopathy affecting premature infants exposed to high oxygen concentrations. Abnormal vessel growth is present at the junction between immature avascular peripheral retina and vascularised posterior retina.	Laser is applied to avascular retina to retard further growth of abnormal vessel into this region. This prevents traction and subsequent retinal detachment
Leaking arterial macroaneurysms	Laser photocoagulation applied to or surrounding the
Dilatation of the retinal arteries that can lead to fluid	macroaneurysm causes it to thrombose or sclerose
leakage or haemorrhages.	thus reducing exudation and risk of haemorrhage
Retinal ischaemia due to vasculitis, retinal vein or	
arterial occlusion	
Retinal hypoxia can result in increased angiogenic	Laser ablation of hypoxic retinal tissue reduces the
growth factor expression, which stimulates	release of angiogenic growth factors that stimulates
neovascularisation of the retina, disc and iris. These	neovascularisation.
can progress to vitreous haemorrhage or neovascular	
glaucoma.	

Laser Delivery in treating with Laser Photocoagulation^{[12] [18]}:

Laser photocoagulation can be applied to the retina viaseveral routes.

- The most common is trans-pupillary laser either performed on slit lamps through specialised contact laser lenses, or with binocular indirect ophthalmoscopy through non-contact lenses.

- The latter is useful for peripheral retinal lesions as this apparatus offers a wider field of

view.

- Laser can also be transmitted via fibreoptics to an endolaser probe for intraocular delivery during vitreo-retinal procedures.

- Contact probes are also available for transscleral application.

- Another sub-threshold laser system, Retina Regeneration Therapy (Ellex 2RT, Ellex Medical Lasers, Atlanta) is currently being evaluated.



The Mechanism of Retinal Photocoagulation^[20]

Oxygen plays an important role in the treatment of an ischaemic disease. Diabetic retinopathy and retinal vein occlusions are ischaemic diseases, characterised by capillary non-perfusion and a lack of blood flow and oxygen. The ischaemic hypoxia stimulates the production of cytokines such as vascular endothelial growth factor (VEGF), resulting in neovascularisation and oedema formation. Traditional laser photocoagulation of the retina simply destroys some of the photoreceptors, reduces the oxygen consumption of the retina and re-establishes a balance between the oxygen supply and demand.

Pan-retinal Photocoagulation^[20] ^[21] It is clinical practice to deliver mild to moderate laser burns that produce a light grey spot on the retina. Such a mild to moderate laser application will coagulate the retinal pigment epithelium and the adjacent photoreceptors, but leave the inner retina intact^[21]. The photoreceptors use more oxygen than most cells in the body and destroying them is an effective way of reducing the oxygen consumption of the retina. A typical pan-retinal photocoagulation pattern of about 1,200–1,500 burns of 0.5mm diameter may reduce the number of photoreceptors and the oxygen consumption of the outer retina by approximately 20%Normally, oxygen from the choroid does not reach the inner retina in humans; however, this is no longer true if the photoreceptor shave been destroyed and the outer retinal oxygen consumption dramatically decreased.

The oxygen flux from the choroid can now penetrate the outer retina without being consumed and can reach the inner retina, where it elevates the oxygen tension^{[22] [23]}and improves hypoxia (see Fig.A)This extra supply of oxygen to the inner retina compensates for the reduced supply by the retinal circulation. Hypoxia is corrected and the production of hypoxia-induced cytokines such as VEGF is normalised^{[24] [25]} (see Fig. B). Hypoxia is the natural stimulant for VEGF. and neovascularization and correction of this hypoxia by laser treatment is a perfect way to stop this process.

Fig A: Schematic Drawing Showing Oxygen Flow from Choroid Through Laser Scar into the Inner Retina^[26]

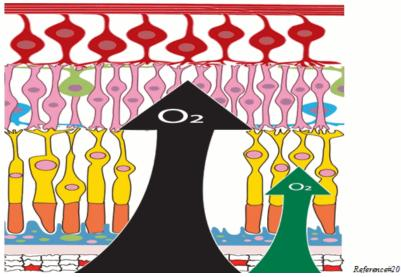

The oxygen flux is represented by a black arrow, coming from the choroid and passing through a laser scar into the inner retina. In the laser scar photoreceptors are replaced by glia and the oxygen consumption is decreased. The oxygen flux from the choroid would normally be consumed by the photoreceptors, shown by the green arrow. As the oxygen consumption of the glia is less than that of photoreceptors, the oxygen flux reaches the inner retina.



Fig B: Flow Diagram Explaining the Effect of Retinal Laser Treatment on Retinal Oedema and Neovascularisation

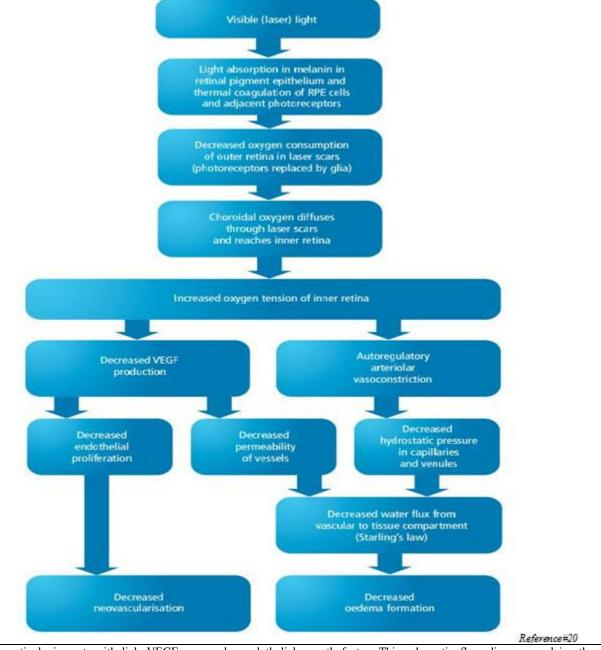

RPE = retinal pigment epithelial; VEGF = vascular endothelial growth factor. This schematic flow diagram explains the mechanism of effect of retinal photocoagulation on retinal neovascularisation and macular oedema in diabetic retinopathy and other ischaemic retinopathies

Prognosis^[6]:

- * <u>Prognostic factors that are favourable for</u> visual loss
- · Well-defined leakage
- · Good peritoneal perfusion

16

- \cdot Criminate exudates of recent onset
 - PharmaTutor Magazine | Vol. 3, Issue 2 | magazine.pharmatutor.org



* Prognostic factors that are unfavourable for

visual loss

- · Diffuse oedema/multiple leaks
- · Lipid deposition in the fovea
- · Macular ischemia
- · Cystoid macular oedema
- Preoperative vision of less than 20/200
- · Hypertension

- The treatment of diabetic retinopathy has tremendous costs, but it has been estimated that this represents only 1/8th of the costs of Social Security payments for vision loss. This cost does not compare to the cost in terms of loss of productivity and quality of life.

- The Early Treatment for Diabetic Retinopathy Study has found that laser surgery for macular oedema reduces the incidence of moderate visual loss from 30% to 15% over a 3-year period.

CONCLUSION

Retinal laser therapy is useful for minimizing fluid leakage from damaged blood vessels in the macula. It is done by cauterizing the leaky vessels. This retinal laser therapy applied to the macula to reduce the risk of substantial worsening of vision from significant diabetic macular oedema (DME). It is performed in a right time in patients who have excellent vision when diagnosed. Laser therapy causes regression of the abnormal blood vessels found in proliferative diabetic retinopathy (PDR). The literature showed that one to several thousand laser burns applied outside the macula reduces the risk of severe vision loss. It is thought that sacrificing some of the peripheral retina, by destroying it with laser burns, turns off the chemical messengers causing abnormal blood vessel proliferation, thereby protecting the macula and vision from more severe injury due to PDR.

A lot of research and effort has gone into developing new medications for treating serious DR before it causes irreversible damage to the retina. While these drugs hold great assure for treating and preventing blindness due to diabetic retinopathy. Laser photocoagulation remains the "gold standard." Even with its limitations, retinal laser therapy has unguestionably saved the vision. Unfortunately, this treatment will not renovate vision that has been lost. For that, we must look for the better outcome with management of individualised patient care. Early identification of the disease will help to prevent the loss of vision. Novel treatment options will hopefully, become the complimentary for the patients with present therapies. Higher energy levels and longer exposure are required to achieve similar photocoagulation effect which leads to a consequence of greater patient discomfort. Fortunately, diode lasers are now available in a variety of visible wavelengths. These portable, economical lasers are fast becoming the favoured option for ophthalmologists purchasing new platforms.

↓ REFERENCES

1. Diabetic retinopathy guidelines; Royal College of Ophthalmologists (Dec 2012)

2. Lawrence, Peter F; Bell, Richard M; Dayton, Merril T (2006). Essentials of surgical specialities. Lippincott Williams & Wilkins

3. (Ockrim Z, Yorston D; managing diabetic retinopathy. BMJ. 2010 Oct 25; 341:c5400. Doi: 10.1136/bmj.c5400.

4. Parodi MB, Bandello F. Branch retinal vein occlusion: classification and treatment. Ophthalmological. 2009; 223(5):298-305. [Medline]

5. Diabetes - type 2; NICE CKS, July 2010

6. Bhavsar AR et al; Diabetic Retinopathy, Medscape, Jun 2012



7. Mohamed Q, Gillies MC, Wong TY; Management of diabetic retinopathy: a systematic review. JAMA. 2007 Aug 22;298(8):902-16.9

8. Liew G, Mitchell P, Wong TY; Systemic management of diabetic retinopathy. BMJ. 2009 Feb 12; 338:b441. Doi: 10.1136/bmj.b441.

9. geteyesmart.org/eyesmart/diseases/diabetic-retinopathy.cfm

10. Virgili G, Parravano M, Menchini F, et al; Antiangiogenic therapy with anti-vascular endothelial growth factor modalities for diabetic macular oedema. Cochrane Database System Rev. 2012 Dec 12; 12:CD007419. Doi: 10.1002/14651858.CD007419.pub3.

11. midatlanticretina.com/retinal-laser-photocoagulation.php

12. J H Lock /University of Malaya Eye Research Centre (UMERC), Department of Ophthalmology/Retinal Laser Photocoagulation /CONTINUING MEDICAL EDUCATION /Med J Malaysia Vol 65 No 1 March 2010

13. Kulkarni GR. Laser-tissue interaction studies for medicine. Bulletin of Material Sciences 1988; 11: 239-44.

14. Krauss JM, Puliafito CA. Lasers in ophthalmology. Lasers Surg Med 1995; 17: 102-59.

15. L'Esperance FA, Jr. An opthalmic argon laser photocoagulation system: design, construction, and laboratory investigations. Trans Am Ophthalmol Soc 1968; 66: 827-904

16. Dyer DS, Bressler SB, Bressler NM. The role of laser wavelength in the treatment of vitreoretinal diseases. Curr Opin Ophthalmol 1994; 5: 35-43.

17. Tasman W, Jaeger EA. Duane's Clinical Ophthalmology. Philadelphia: Lippincott Williams & Wilkins, 2005.

18. Freeman WR, Bartsch DU. New ophthalmic lasers for the evaluation and treatment of retinal disease. Aust N Z J Ophthalmol 1993; 21: 139-46

19. McAllister IL, Constable IJ. Laser-induced chorioretinal venous anastomosis for treatment of nonischemic central retinal vein occlusion. Arch Ophthalmol 1995; 113: 456-62.

20. Einar Stefánsson /The Mechanism of Retinal Photocoagulation /Posterior Segment Retina /EUROPEAN OPHTHALMIC REVIEW /TOUCH BRIEFINGS 2008

21. Novack RL, Stefansson E, Hatchell DL, Intraocular pressure effects on optic nerve-head oxidative metabolism measured in vivo, Graefes Arch Clin Exp Ophthalmol, 1990;228:128–33

22. Molnar I, Poitry S, Tsacopoulos M, et al., Effect of laser photocoagulation on oxygenation of the retina in miniature pigs, Invest Ophthalmol Vis Sci, 1985;26:1410–14

23. Landers MB III, Stefansson E, Wolbarsht ML, Panretinal photocoagulation and retinal oxygenation, Retina, 1982;2:167–75.

24. Augustin AJ, Keller A, Koch F, et al., Effect of retinal coagulation status on oxidative metabolite and VEGF in 208 patients with proliferative diabetic retinopathy, Klin Monatsbl Augenheilkd, 2001;218:89–94

25. Lip PL, Belgore F, Blann AD, et al., Plasma VEGF and soluble VEGF receptor FLT-1 in proliferative retinopathy: relationship to endothelial dysfunction and laser treatment, Invest Ophthalmol Vis Sci, 2000;41:2115–19

26. Pournaras CJ, Retinal oxygen distribution. Its role in the physiopathology of vasoproliferative microangiopathies, Retina, 1995; 15:332–47.